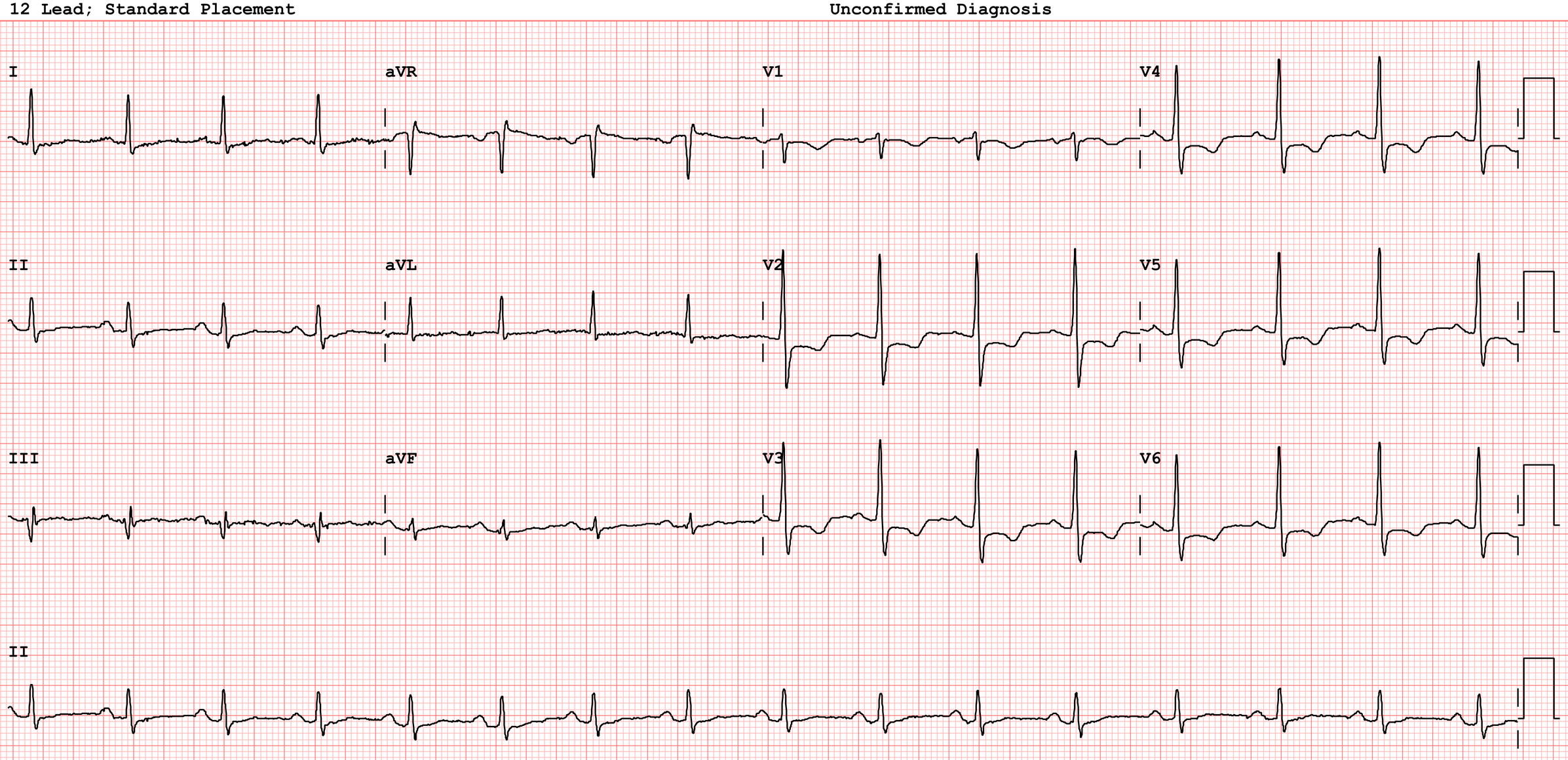
RAVULA SAIDULU 06/04/2021 10:47:24

52 Years Male SRINIVASA HEART CENTRE,HNK,WGL.

Rate	94	. SINUS RHYTHM	normal P axis, V-rate 50- 99
RR	638	. ABNORMAL R-WAVE PROGRESSION, EARLY TRANSITION	QRS area>0 in V2
PR	151	. REPOL ABNRM SUGGESTS ISCHEMIA, ANTEROLATERAL	ST dep, T neg, I aVL V2-V6
QRSD	102	. BASELINE WANDER IN LEAD(S) V2	
QT	366		
QTcB	458		
QTcF	425		
--AXIS--			
P	47		
QRS	11		
T	47		

- ABNORMAL ECG -

12 Lead; Standard Placement Unconfirmed Diagnosis



Device: Speed: 25 mm/sec Limb: 10 mm/mV Chest: 10.0 mm/mV F 60~ 0.15-150 Hz 100B CL P?